





# Necrotising Enterocolitis (NEC): Diagnosis and management in NICU

Sites where Local Guideline applies	Neonatal Intensive Care Unit JHCH		
This Local Guideline applies to:			
1. Adults	No		
2. Children up to 16 years	No		
3. Neonates – less than 29 days	Yes Approval gained from the Children Young People and Families Network on 28 <sup>th</sup> September 2017		
Target audience	Clinicians caring for infants in NICU and SCN		
Description	Provides information on assessment and management of an infant with NEC		
National Standard	Standard 3: Preventing & Controlling Healthcare Related Infections		

Go to Guideline

Keywords	Gastrointestinal, GIT, Necrotising Enterocolitis, NEC, Preterm,	
	Sepsis, Neonatal, NICU, JHCH	
Document registration number	JHCH_NICU_16.06	
Replaces existing document?	Yes	
Registration number and dates of	Necrotising Enterocolitis (NEC) Diagnosis and management	
superseded documents	in NICU 5:5: 8 .13	
Polated Logislation Australian Standard NSW Ministry of Health Policy Directive or Guideline National		

Related Legislation, Australian Standard, NSW Ministry of Health Policy Directive or Guideline, National Safety and Quality Health Service Standard (NSQHSS) and/or other, HNE Health Document, Professional Guideline, Code of Practice or Ethics:

<u>NSW Health Policy Directive 2014\_032 Clinical Procedure Safety</u>
 <u>NSW Health Policy Directive 2017\_013 Infection Prevention and Control Policy</u>

Prerequisites (if required)	N/A
Local Guideline note	This document reflects what is currently regarded as safe and appropriate practice. The guideline section does not replace the need for the application of clinical judgment in respect to each individual patient but the procedure/s <b>require mandatory compliance</b> . If staff believe that the procedure/s should not apply in a particular clinical situation they must seek advice from their unit manager/delegate and document the variance in the patient's health record.
Position responsible for the Local Guideline and authorised by	Pat Marks. General Manager / Director of Nursing CYPFS
Contact person	Jenny Ormsby CNE/NICU Guideline Coordinator, NICU JHCH
Contact details	Jennifer.Ormsby@hnehealth.nsw.gov.au Phone 02 4985 5304
Date authorised	26 <sup>th</sup> June 2017
This document contains advice on therapeutics	Yes Approval gained from Local Quality Use of Medicines Committee on October 2017
Issue date	18 <sup>th</sup> December 2017
Review date	18 <sup>th</sup> December 2020

Note: Over time links in this document may cease working. Where this occurs please source the document in the PPG Directory at: <u>http://ppg.hne.health.nsw.gov.au/</u>

#### PURPOSE AND RISKS

This local clinical procedure has been developed to provide instruction to the health clinician and to ensure that the risks of harm to the infant associated with NEC are prevented, identified and managed.

The risks are:

- Preterm infant with immature GIT
- Ischaemic injury during pregnancy, intra partum or post-partum

The risks are minimised by:

- Understanding of the importance and relevance of clinical history taking
- Clinicians having knowledge of signs and symptoms of NEC to recognise early
- Clinicians seeking assistance if the infant is displaying symptoms outside the normal limits
- Following the instructions set out in the clinical procedure
- Awareness of the consequences of the risks to the infant e.g. preterm infant and not receiving breast milk

Risk Category: Clinical Care & Patient Safety

#### GLOSSARY

Acronym or Term	Definition
CRP	C-reactive protein
NEC	Necrotising enterocolitis
N-Pass	Neonatal Pain and Sedation Score

#### Necrotising Enterocolitis (NEC): Diagnosis and management in NICU

<u>Top</u>

Introduction/Incidence

Risk factors

Pathogenesis

<u>Consequences</u>

**Clinical presentation** 

Investigations

Treatment

Long-term management

<u>Prevention</u>

#### GUIDELINE

This Guideline does not replace the need for the application of clinical judgment in respect to each individual patient.

#### Staff Preparation

It is mandatory for staff to follow relevant: "Five moments of hand hygiene", infection control, moving safely/safe manual handling, documentation practices and to use HAIDET for patient/carer communication: Hand hygiene Acknowledge, Introduce, Duration, Explanation, Thank you or closing comment.

# Rationale

Necrotising enterocolitis (NEC) is the most common gastrointestinal emergency in neonates, occurring mainly in preterm infants, and can result in significant morbidity and mortality.

## Introduction

It is a disease of unknown etiology with multifactorial pathogenesis.

# Incidence

The incidence of NEC is between 0.3 and 3 per 1000 live births. The risk of developing NEC is inversely related to gestational age at birth with the extremely premature infant at greatest risk. It is estimated 10% of very low birth weight infants develop NEC. NEC also occurs in term infants at a rate of 0.05/1000 live births.

The incidence of NEC for neonates born at less than 32 weeks gestation in the neonatal intensive care unit at JHCH has been ~2.4% over the past 10 years (~10% for neonates < 28 weeks gestation). The mortality related to NEC requiring surgical intervention has been over 50% and is much higher in extremely low birth weight (ELBW, < 1000 g birth weight) neonates in the JHCH cohort.

## **Risk factors**

<u>Top</u>

Top

Prematurity and intrauterine growth restriction are found consistently to predispose to NEC. NEC is associated with conditions that reduce mesenteric blood flow that may lead to intestinal ischaemia/hypoxia and injury.

- 1. **Gestational age**: Prematurity is the main risk factor with > 90% of infants who develop NEC born prematurely.
- Enteral feeding: The majority of infants (> 90%) that develop NEC have received enteral feeds. However, NEC can occur in infants who have never been fed.
- Type of feed: NEC is rare in infants fed exclusively with breast milk. Prospective, non-randomised studies have shown NEC to be 6–10-times more common among formula fed babies and 3 times more common in formula plus breast milk, compared to those fed breast milk alone<sup>8</sup>.

- 4. **Associated organisms**: The most frequently isolated bacteria are gram negative: *Klebsiella, E coli, Enterobacter* (these 3 are isolated in over half of cases); anaerobes: *Clostridia, Bacteroides*; gram positive: *Staph. epidermidis, Enteroccoci.* Virus and fungi, especially *Candida spp.*, have also been implicated.
- 5. **Blood flow abnormalities**: Absent or reversed umbilical artery flow on antenatal ultrasound scans and low systemic blood flow and hypotension requiring inotropes in the neonatal period are associated risk factors. Babies with severe IUGR are also at risk of antenatal blood flow abnormalities.
- 6. **Perinatal asphyxia:** It has been shown to be a risk factor mainly for NEC occurring in infants > 32 weeks.
- 7. **No antenatal steroids**: Antenatal steroids given for preterm labour with rupture of membranes significantly decrease the incidence of NEC (by 50%).
- 8. Polycythaemia
- 9. Congenital heart disease
- 10. Exchange transfusion

About 10% of NEC cases can occur in term babies. Infants who are at risk of bowel hypoperfusion (e.g. congenital heart disease) or infants with perinatal asphyxia are at risk. On rare occasions, NEC can develop in infants with **no** identifiable risk factors.

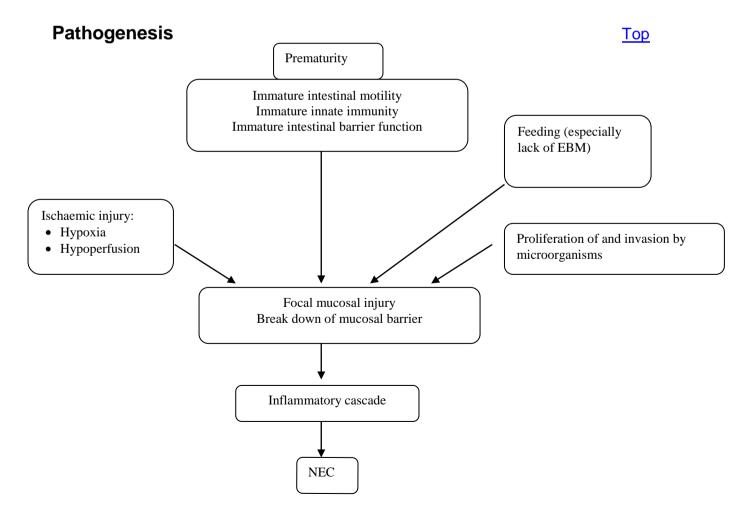

# Pathology

NEC can affect all portions of the gastrointestinal tract (GIT) but most commonly the jejunum, terminal ileum and proximal colon. An infant's GIT with NEC shows mucosal and transmural necrosis, haemorrhage, inflammation, ulceration and reparative changes.

# Consequences

## Mortality

Mortality rate of NEC is high – 20 to 40% (higher in extremely low birth weight infants). At JHCH NICU, the overall mortality rate from NEC has been 35% rising to 65% for ELBW infants and 50% for infants with Stage III NEC.

### Intestinal sequelae

At discharge, many infants have a high prevalence of adverse intestinal sequelae and remain at significant risk of undernutrition, recurrent illness, gastrointestinal complications, poor growth and recurrent hospitalisation. These are associated with:

- Strictures: The most common long-term GIT complication, present in up to 35% of infants who have had NEC. They occur in both surgically and medically treated NEC. The most common site is at the junction of the descending and sigmoid colon. Potential indicators of stricture formation are failure to thrive, feeding intolerance, altered stool pattern or bowel obstruction.
- Short bowel syndrome: Seen in 25% of infants that undergo surgery.
- Bowel obstruction: In 5% of patients who have had surgery for NEC.
- Cholestasis: Secondary to prolonged TPN
- **Uncommon sequelae**: Fistula, abscess, recurrent NEC, malabsorption, enterocyst formation

## Neurodevelopmental sequelae

NEC is significantly associated with increased neurodevelopmental morbidity independent of other factors and is more common in infants who have required surgery compared with medically-treated infants with NEC.

#### Growth

Normal catch-up growth is seen in infants with NEC who were managed conservatively. There is an increased incidence of growth failure in infants who required surgery, developed short bowel syndrome and/or were on prolonged TPN.

# **Clinical Presentation**

- NEC varies greatly. Infants may have a sudden onset with rapid clinical deterioration or it may evolve slowly over a few days. Consider NEC if any of the following signs are present:
  - –Nonspecific for GIT: Feed intolerance, abdominal distension, occult blood in stool

Top

Top

- Specific for GIT: Increased abdominal distension with tenderness, abdominal wall oedema, decreased or absent bowel sounds, bilestained gastric aspirates, bloody stool.
- Systemic: Temperature instability, apnoea, persistent acidosis, thrombocytopenia, anaemia, neutropenia and cardiovascular compromise such as hypotension, oliguria, shock

# **Differential diagnosis**

- Sepsis with ileus
- Bowel obstruction, volvulus and malrotation
- **TPN peritonitis:** Make sure the umbilical venous catheters are in the right position on abdominal X-rays. TPN peritonitis can mimic NEC and rapidly progress to abdominal compartment syndrome. If in doubt, get an abdominal US done. A diagnostic peritoneal tap might have to be performed after surgical referral. Refer to CPG for details. <u>Umbilical lines in NICU\_NICU\_10.03</u>
- **Spontaneous intestinal perforation:** This appears to be a distinct clinical entity in the VLBW infant, differentiated from NEC surgically by isolated perforation often at the terminal ileum with normal bowel. AXR shows no evidence of pneumatosis intestinalis. The infant usually presents early within the first week of life with minimal systemic signs. However, despite extensive literature on the subject, there has been an ongoing debate on whether this condition represents a mild form of necrotising enterocolitis or a distinct entity
- **Systemic candidiasis:** Clinical signs are often similar to NEC with abdominal distension seen in half these infants; metabolic disturbances, hypotension and thrombocytopenia also occur

Objective staging criteria developed by Bell have been widely adopted or modified to help tailor therapy according to disease severity.[Bell MJ, Ternberg JL, Feigin RD, Keating JP, Marshall R, Barton L *et al.* Neonatal necrotizing enterocolitis: therapeutic decisions based upon clinical staging. *Ann Surg* 1978 and Kliegman RM, Walsh MC. Neonatal necrotizing enterocolitis: pathogenesis, classification, and spectrum of disease. *Curr Probl Pediatr* 1987]

Stage	Systemic signs	Intestinal signs	Radiographic signs	Management
I – Suspected NEC	<ul> <li>Mild, nonspecific, systemic signs such as apnoea, bradycardia, and temperature instability are present</li> </ul>	<ul> <li>Mild intestinal signs such as increased gastric residuals and mild abdominal distension are present</li> </ul>	<ul> <li>Radiographic findings can be normal or can show some mild nonspecific distension</li> </ul>	<ul> <li>Treatment is keep on a diet of nothing-by-mouth (NPO) with antibiotics for 3 days</li> <li>Intravenous (IV) fluids, including total parenteral nutrition (TPN)</li> </ul>
IIA – Mild NEC	<ul> <li>Patient is mildly ill</li> <li>Diagnostic signs include the mild systemic signs present in stage I</li> </ul>	<ul> <li>Intestinal signs include all of the signs present in stage I</li> <li>Infant also has absent bowel sounds and abdominal tenderness</li> </ul>	Radiographic findings show ileus and/or pneumatosis intestinalis	<ul> <li>Treatment includes support for respiratory and cardiovascular failure, including fluid resuscitation, NPO, and antibiotics for 14 days. Surgical consultation should be considered. After stabilisation, TPN should be provided during the period that the infant is NPO</li> </ul>
IIB – Moderate NEC	<ul> <li>Patient is moderately ill.</li> <li>Diagnosis requires all of stage I signs plus the systemic signs of moderate illness, such as mild metabolic acidosis and mild thrombocytopenia</li> </ul>	Abdominal examination reveals definite tenderness, perhaps some erythema or other discoloration, and/or right lower quadrant mass	<ul> <li>Radiographs show portal venous gas with or without ascites in addition to pneumatosis intestinalis.</li> </ul>	Treatment includes support for respiratory and cardiovascular failure, including fluid resuscitation, NPO, and antibiotics for 14 days. Surgical consultation should be considered. After stabilisation, TPN should be provided during the period that the infant is NPO

Stage	Systemic signs	Intestinal signs	Radiographic signs	Management
IIIA – Advanced NEC	<ul> <li>Patient has severe necrotising enterocolitis with an intact bowel</li> <li>Diagnosis requires all of the above conditions, with the addition of hypotension, bradycardia, respiratory failure, severe metabolic acidosis, coagulopathies, and/or neutropenia</li> </ul>	<ul> <li>Abdominal examination shows marked distension with signs of generalised peritonitis</li> </ul>	Radiographic examination reveals definitive evidence of ascites	<ul> <li>Treatment involves NPO for 14 days, fluid resuscitation, inotropic support, and ventilator support</li> <li>Surgical consultation should be obtained</li> <li>TPN should be provided during the period of NPO</li> </ul>
IIIB – Advanced NEC	Patient is severely ill with all of above signs		Radiographic examination reveals pneumoperitoneum	Treatment similar to recommendations for IIIA

# Investigations

### Laboratory

- **FBC**: **Thrombocytopenia** is often seen. There can be associated anaemia and neutropenia
- C-reactive protein (CRP)
- Blood film: Haemolysis and toxic changes
- Electrolyte abnormalities especially hyponatraemia
- Arterial, venous or capillary blood gas: For evidence of acidosis, hypoxia or hypercarbia
- **Coagulation profile**: If there is active bleeding.
- **Blood cultures**: Positive blood cultures are found in less than 1/3 of cases. Bacterial and fungal cultures may be helpful in management

### Imaging

Both a supine AP abdominal and left-lateral decubitus X-ray are essential for the diagnosis of suspected NEC. It is important to note that radiological findings associated with NEC are not seen in all infants. Infants with suspected/established NEC require serial abdominal X-rays (6–8<sup>th</sup> hourly – check with Neonatal consultant).

For examples of X-rays on NEC please follow the link: <u>Teaching Resources-radiology</u>

## X-ray findings include:

- Dilated and thickened bowel loops ± air-fluid levels
- Pneumatosis intestinalis (intramural gas); the radiological hallmark of NEC
- Pneumoperitoneum: Best seen under the diaphragm in the left-lateral decubitus AXR. Less commonly, on the AP film it is seen as a central collection of free air ('football sign')
- Persistently distended loop of bowel
- Portal venous gas
- Gasless abdomen

**Contrast studies:** These are best avoided during the acute illness as there is a high risk of gastrointestinal perforation.

# **Treatment guideline**

Treatment is directed towards prevention of further injury and recognition and removal of gangrenous bowel. Serial physical examinations and investigations should be done to guide duration of treatment.

# Principles of treatment

- Bowel rest and nutrition
- Intravenous antibiotics
- Fluids and cardiovascular support
- Respiratory support
- Correction of acidosis
- Analgesia
- Surgery

## Bowel rest and nutrition

- Stop enteral feeding. Conventionally the duration of no enteral feed is 7–14 days. This is empirical with no available evidence to support it. Consider earlier recommencement of feed if gut function has returned to normal, i.e. soft, nondistended, non-tender abdomen with normal bowel sounds and minimal gastric residuals
- Gastric decompression with a large bore 8–10F orogastric tube placed on free drainage
- Commencement of intravenous fluids
- TPN should be commenced unless there is severe acidosis
- Correction of electrolyte disturbances

Gradual reintroduction of feed: Rate – no more than 20 mL/kg/day increments; type – ideally, expressed breast milk. Following the reintroduction of feeds, up to 10% of infants show increased gastric residuals and abdominal distension.

## Intravenous antibiotics: (for drug dosage see NICU Drug protocols)

- Broad-spectrum, intravenous antibiotic cover against gram positive and negative organisms should be commenced as soon as the diagnosis is considered. Because of the prominence of anaerobic bacteria, the routine inclusion of –an anti-anaerobic drug is suggested. Clinical trials of definitive management regimens are lacking, but therapy should be determined by the sensitivity of local organisms
- The recommended antibiotic regimen is <u>ampicillin</u> and <u>gentamicin</u> with anaerobic cover using <u>Metronidazole</u>. <u>Vancomycin</u> (instead of ampicillin) may sometimes be used in infants < 28 weeks gestation due to their higher susceptibility to nosocomial coagulase negative staphylococci sepsis.</li>
- The duration of antibiotic treatment is usually 7–14 days. Again this is convention without evidence to support it. Stopping earlier may be considered if the baby is tolerating oral feeds and is clinically improved

• Infectious disease consult should be obtained for further guidance regarding antibiotic cover depending on blood culture results

## Cardiovascular support

Many infants will be hypovolaemic as a result of capillary leak, third spacing and hypoalbuminaemia and may require aggressive fluid resuscitation. Volumes starting from 20 mL/kg up to 60 mL/kg may be required. To assist in management, assessment of cardiac haemodynamics should be considered.

### Haematological support

Any haematological abnormalities (e.g. anaemia, thrombocytopenia and coagulopathies) should be corrected appropriately (washed RBCs if T-activation is present)

- <u>FFP</u>
- Platelets
- Cryoprecipitate

### **Respiratory support**

Mechanical ventilation may be required if there are increasing oxygen requirements, apnoea or acidosis. Infants with NEC may continue to receive CPAP unless contraindicated (suspected intestinal perforation; tense abdominal distension).

#### **Correction of acidosis**

The acidosis in NEC is mixed. Correct the respiratory component (hypercarbia and acidosis from hypoventilation) with appropriate ventilatory support. The initial metabolic component is usually from hypoperfusion and requires fluid support.

#### Analgesia

Assessment of pain should be recorded using The Neonatal Pain and Sedation Score (N-Pass). Follow link to CPG <u>Assessment and Management of pain in the Neonate</u>. If required, commence <u>morphine</u> infusion at 10–20 microgram/kg/hr.

#### Surgery

*Early consultation* with a paediatric surgeon is essential once the diagnosis has been considered. The decision for surgery is based on taking into account both the clinical context of the presentation as well as the acute problem itself.

Indications for surgery:

- Definitive indication: Perforation of the gut as evidenced by free air on X-ray or US
- <u>Relative Indications</u>: Failure of medical management with
- 1) Abdominal mass
- 2) Refractory acidosis
- 3) Refractory thrombocytopenia
- 4) Portal venous gas
- 5) Fixed loop on serial X-ray
- 6) Positive paracentesis
- 7) Ascites with gasless abdomen

# Long term management of NEC

- Parents must be instructed about the signs of bowel obstruction
- Medical and surgical follow-up after discharge
- Contrast studies for strictures should be done if clinically indicated
- Appropriate developmental follow-up

# Prevention

<u>Top</u>

Top

Probiotics are live microorganisms that increase natural intestinal defences by regulating inflammatory responses, cellular proliferation and apoptosis. Several studies have demonstrated the efficacy and safety of prophylactic, enteral probiotic administration in the prevention of necrotising enterocolitis in infants with very low birth weight. A Cochrane review on this topic analysed 24 trials and demonstrated that enteral <u>probiotics</u> supplementation significantly reduced the incidence of severe necrotising enterocolitis and associated mortality.

# References

http://www.slhd.nsw.gov.au/rpa/neonatal%5Ccontent/pdf/guidelines/nec.pdf

http://www.adhb.govt.nz/newborn/TeachingResources/radiology/nec.htm

Stoll BJ. Epidemiology of necrotising enterocolitis. *Clin Perinatol* 1994; **21:** 205-218.

Snyder CL, Gittes GK, Murphy JP, Sharp RJ, Ashcraft KW, Amoury RA. Survival after necrotizing enterocolitis in infants weighing less than 1,000g. 25 years' experience at a single institution. *J Pediatr Surg* 1997; **32(3):** 434-7.

Bolisetty S, Lui K, Oei J, Wojtulewicz J. A regional study of underlying congenital diseases in term neonates with necrotizing enterocolitis. *Acta Paediatr.* 2000; **89:** 1226–30.

Ng S. Necrotizing enterocolitis in the full-term neonate. *J Paediatr Child Health* 2001; **37**: 1–4

McElhinney DB, Hedrick HL, Bush DM, Periera GR, Stafford PW, Gaynor WJ, Spray TL, Wernovsky G. Necrotising Enterocolitis in neonates with congenital heart disease: risk factors and outcomes *Pediatrics* 2000; **106(5)**: 1080-1087.

Malcolm G, Ellwood D, Devondale K, Beilby R, Henderson-Smart. Absent or reversed end diastolic flow velocity in the umbilical artery and necrotising enterocolitis: a case control study. *Arch Dis Child* 1991; **66**: 805-7

Bhatt AB, Tank PD, Barmade KB, Damania KR. Abnormal Doppler low velocimetry in the growth restricted fetus as a predictor of necrotising enterocolitis. *J Postgrad Med* 2002; **48(3):** 182-5.

Lucas A, Cole TJ Breast milk and necrotising enterocolitis Lancet 1990; 336: 1519-23

McGuire W, Anthony MY .Donor human milk versus formula for preventing necrotising enterocolitis in preterm infants: systematic review. *Arch Dis Child Fetal Neonatal Ed* 2003; **88(1):** F11-4

Kennedy KA, Tyson JE, Chamnanvanakij S. Rapid versus slow rate of advancement of feedings for promoting growth and preventing necrotizing enterocolitis in parenterally fed low-birth-weight infants (Cochrane Review). In: *The Cochrane Library,* Issue 2, 2002. Oxford: Update Software

Tyson JE, Kennedy KA. Minimal enteral nutrition for promoting feeding tolerance and preventing morbidity in parenterally fed infants (Cochrane Review). In: *The Cochrane Library,* Issue 2, 2002. Oxford: Update Software.

Beeby PJ, Jeffery H. Risk factors for necrotising enterocolitis: the influence of gestational age. *Arch Dis Child* 1992; **67:** 432-5

Bernstein IM, Horbar JD, Badger GJ, Ohlsson A, Golan A. Morbidity and mortality among very low birth weight neonates with intrauterine growth restriction. The Vermont Oxford Network. *Am J Obstet Gynecol* 2000; **182(1):** 198-206.

Osborn DA, Evans N, Kluckow M. Hemodynamic and antecedent risk factors of early and late periventricular/intraventricular hemorrhage in premature infants. *Pediatrics* 2003;**112(1.1):** 33-9.

Barrington KJ. Umbilical artery catheters in the newborn: effects of position of the catheter tip (Cochrane Review). In: *The Cochrane Library*, Issue 2, 2002. Oxford: Update Software

Ford H, Watkins S, Reblock K, Row M. The role of inflammatory cytokines and nitric oxide in pathogenesis of necrotising enterocolitis. *J Pediatr Surg* 2001; **36:** 799-803.

Moss RL, Das JB, Raffensperger JG. Necrotizing enterocolitis and total parenteral nutrition associated cholestasis. *Nutrition* 1996; **12(5):** 340-3.

Tobiansky R, Lui K, Roberts S etal. Neurodvelopmental outcome in very low birth weight infants with necrotizing enterocolitis requiring surgery. *J Paediatr Child Health* 1995;31:233-6.

Sonntag J, Grimmer I, Scholz etal: Growth and developmental outcome of very low birth weight infants with necrotising enterocolitis. *Acta Paediatr* 2000; **89:** 528-32.

Hintz SR, Kendrick DE, Stoll BJ, Vohr BR, Fanaroff AA, Donovan EF, etal. Long-Term Neurodevelopmental Outcome of Extremely Low Birth Weight (ELBW) Infants after Necrotizing Enterocolitis. *Pediatric Academic Societies meeting*, 2003. Abstract.

Pumberger W, Mayr M, Kohlhauser C, Weninger M. Spontaneous localised intestinal perforation in very - low birth weight infants: a distinct clinical entity different from necrotizing enterocolitis. *J Am Coll Surg* 2002; **195(6)**: 796-803.

Fotter R, Sorantin E. Diagnostic imaging in necrotising enterocolitis. *Acta Paediatr Suppl* 1994; **396:** 41-4.

AlFaleh K, Anabrees J. Probiotics for prevention of necrotizing enterocolitis in preterm infants. Cochrane Database of Systematic Reviews 2014, Issue 4. Art. No.: CD005496

DEVELOPED BY:	Dr Anil Lakkundi, Neonatologist NICU
UPDATED BY:	Dr Anil Lakkundi, Neonatologist NICU May 2016
REVIEWED:	Vivienne Whitehead CNE NICU JHCH Laura Street NNP NICU JHCH Mark Amey NNP NICU JHCH Aniruddh Deshpande, Paediatric Surgeon JHCH Michelle Jenkins Senior Pharmacist JHCH Ian Whyte Director Clinical Toxicology & Pharmacology CMH
APPROVED:	NICU Operational, Planning & Management Committee 25/06/2017 CQ&PCC 28/06/2017

#### IMPLEMENTATION, MONITORING COMPLIANCE AND AUDIT

1. Following approval of the guideline it will be communicated to staff via the HUB and email and placed on the PPG.

2. Incident investigations associated with this Guideline and Procedure will include a review of process.

3. The Guideline and Procedure will be amended in line with the recommendations.

4. The person or leadership team who has approved the Guideline and Procedure is responsible for ensuring timely and effective review of the Guideline and Procedure.

5. Evaluation will include a review of the most current evidence as well as a consideration of the experience of Neonatal staff at JHCH in the implementation of the Guideline and Procedure.

#### FEEDBACK

Any feedback on this document should be sent to the Contact Officer listed on the front page.