





# Head Ultrasound in NICU

Sites where Local Guideline applies Neonatal Intensive Care Unit, JHCH

This Local Guideline applies to:

Adults No
 Children up to 16 years No

3. Neonates – less than 29 days Yes. Approved by CYPFS 26/09/2017

Target audience All NICU medical and Nursing staff

**Description**This guideline provides information to the clinician regarding

use of head ultrasound as a diagnostic tool

# **Go to Guideline**

**Keywords** Head ultrasound scans (HUS), hydrocephalus, intracranial,

intraventricular, perventricular haemorrhage premature,

preterm, ultrasonographer, ventriculomegaly

Document registration number JHCH\_NICU\_05.02

Replaces existing document? No Registration number and dates of N/A

superseded documents

Related Legislation, Australian Standard, NSW Ministry of Health Policy Directive or Guideline, National Safety and Quality Health Service Standard (NSQHSS) and/or other, HNE Health Document,

**Professional Guideline, Code of Practice or Ethics:** 

Prerequisites (if required) NSW Health Policy Directive 2014\_036 Clinical Procedure Safety

NSW Health Policy Directive PD 2017 013 Infection Control and

Prevention Policy

**Local Guideline note**This document reflects what is currently regarded as safe and appropriate practice.

The guideline section does not replace the need for the application of clinical judgment in respect to each individual patient but the procedure/s **require mandatory compliance**. If staff believe that the procedure/s should not apply in a particular clinical situation they must seek advice from their unit manager/delegate

1

and document the variance in the patients health record.

Position responsible for the

Local Guideline and Parauthorised by

Pat Marks. General Manager / Director of Nursing

CYPFS

Contact person Jenny Ormsby Guideline Development Coordinator NICU JHCH

Contact details Jennifer.Ormsby@hnehealth.nsw.gov.au

No

Date authorised 27/09/2017

This document contains

advice on therapeutics

 Issue date
 29/09/2017

 Review date
 29/09/2020

Note: Over time links in this document may cease working. Where this occurs please source the document in the PPG Directory at: <a href="http://ppg.hne.health.nsw.gov.au/">http://ppg.hne.health.nsw.gov.au/</a>

### **Purpose and Risk**

This local clinical procedure has been developed to provide instruction to the health clinician and to ensure that the risks of harm to the child associated with receiving a head ultrasound are, identified and managed.

# The risks are:

- Missed procedure
- Cold infant
- Interruption to ventilatory support

# The risks are minimised by:

- Clinicians booking in head ultrasounds at appropriate times
- Bedside nurse assisting ultrasonographer during procedure to minimize heat loss and disruption to ventilator support
- Following the instructions set out in the clinical procedure

Risk Category: Clinical Care & Patient Safety

#### **GLOSSARY**

Acronym or Term	Definition
HUS	Head Ultrasound Scan
IVH	Intraventricular Haemorrhage
PVL	Periventricular Leucomalacia
GA	Gestational age
NDI	Neurodevelopmental impairment
ELBW	Extremely low birth weight
СР	Cerebral Palsy

#### **GUIDELINE**

This Guideline does not replace the need for the application of clinical judgment in respect to each individual patient.

# **Cranial Ultrasounds for neonates**

## **Background**

Head ultrasound scans (HUS) are commonly performed in neonates, particularly preterm neonates, for detection of cerebral lesions. The abnormalities most often detected in preterm neonates are intraventricular haemorrhage (IVH), white matter changes or periventricular leukomalacia (PVL), periventricular echogenicity (PVE) and ventriculomegaly<sup>1</sup>. HUS is an important tool for the diagnosis of lesions where medical management may be required (such as post-haemorrhagic hydrocephalus) and for detection of lesions, such as IVH and PVL, because of their potential association with adverse long term neurodevelopmental outcomes. Many premature neonates with IVH will be clinically asymptomatic, thus IVH would not be detected without the use of routine HUS.

### Who and when to screen with Cranial Ultrasound Scan

#### Incidence of IVH

IVH has been attributed to alterations in cerebral blood flow which can lead to hypoxic ischaemic reperfusion injury of the germinal matrix. Potential risk factors for IVH in premature infants include, extreme prematurity ,ELBW, lack of antenatal steroids, chorioamnionitis / infection, hypotension, acidosis, asphyxia, birth outside a tertiary referral centre and a complicated respiratory course<sup>1,2</sup>.

There is an increased risk of severity of IVH with decreasing gestational age and weight. NICUS data (1998-2004, n=2414) for <29 weeks GA neonates demonstrated 34% had a documented IVH, mainly grade I-II (63%) <sup>3</sup>. Our local IVH rates are similar to this. (IVH grading system as per ANZNN data dictionary attached in Appendix)

Australian and New Zealand Neonatal Network (ANZNN) data for the slightly older GA group demonstrate that up to 91% of babies born from 28-31 weeks will have no IVH and <1.4% will have a grade 4 IVH <sup>4</sup> (Table attached in Appendix). Harding *et al.* and Harris *et al.* similarly showed around a 1% rate of severe IVH in infants > 29 and > 30 weeks respectively and the infants with IVH all had risk factors for IVH or clinical symptoms that would warrant screening HUS <sup>5,6</sup>. Thus less intense monitoring is feasible in this more advanced GA group.

#### When does an IVH occur?

The majority of cases of IVH in premature infants occur within the first 3 days of life <sup>2,7,8</sup>. Almost a third will have changes as early as 1 hour after birth and up to 50% occur on the first day. If HUS is performed on day 4-5, over 90% of IVH will be detected.

### Risk factors for IVH and other HUS abnormalities

Potential risk factors for IVH in premature infants are listed above. Neonates who have received postnatal steroids have been shown to be at a higher risk for developing cystic white matter lesions on HUS<sup>1</sup>. Ventriculomegaly is a common HUS finding most often due

to cerebral injury. Hydrocephalus can occur in preterm neonates mainly as a result of severe IVH and subsequent obstruction of CSF pathways in up to 30% of cases<sup>10, 11</sup>.

# Why it is important to detect intracranial abnormalities

Infants with higher grades of IVH have significantly higher mortality rates. Bolisetty *et al.* showed a mortality rate of 62% in their cohort of <29 week neonates with grade III-IV IVH, as compared to a much lower 15% in the infants with a grade I-II IVH<sup>3</sup>. Mortality in this cohort includes those who died due to redirection of care. Neonates with no IVH in this cohort had a mortality rate of 11%. Higher rates of neurodevelopmental impairment (NDI) are seen in preterm babies with IVH compared to matched controls. The data presented by Bolisetty et al. showed the rate of moderate to severe NDI\* for each grade of IVH respectively were; grade I 21%, grade II 24%, grade III 41% and grade IV 46%, compared to 12 % with no IVH.

\*(Moderate neurosensory impairment (or NDI) was defined as the presence of developmental delay (GMDS-GQ or BSIDII-MDI between 2 and 3 SD below the mean), moderate CP (able to walk with the assistance of aids), or deafness (requiring amplification with bilateral hearing aids or cochlear implant). Severe neurosensory impairment was defined as developmental delay (GMDS-GQ or BSIDII-MDI <3 SD below the mean), severe CP (unable to walk with the assistance of aids), or bilateral blindness).

Other HUS findings such as PVL and ventriculomegaly are also important to identify given their potential association with NDI<sup>9</sup>. Periventricular echodensities (PVE) are another common finding on preterm neonatal HUS<sup>1</sup>. PVE is generally seen within the first week of birth, the majority gradually resolving before term. However it must be noted that normal HUS does not preclude the development of NDI; up to 50% of children with CP born preterm in one study had normal HUS<sup>9</sup>.

## Thus who and when should we scan with cranial US

## 1. Screening HUS

**Preterm neonates: <30 weeks and / or < 1250g**: 1<sup>st</sup> HUS on day 5-7, then 2<sup>nd</sup> on day 28

- If grade III-IV IVH has occurred then more frequent HUS are recommended, at least weekly in the first month, to monitor for the development of post-haemorrhagic hydrocephalus (see below).
- In ELBW neonates HUS are recommended at the discretion of the treating team when there is concern regarding clinical deterioration or if further information is needed.

Our previous practice was to perform HUS on all babies <32 weeks GA, which has now been lowered to <30 weeks after review of the literature. With regard to this group of babies from 30-31 weeks completed GA, JHCH NICU incidence of IVH from 2011-2015 was 14%, with only 1% being grade III-IV, this is similar to published data (ANZNN data attached in appendix). Most babies with a severe IVH will be clinically unwell and have risk factors for IVH that would warrant a HUS. In terms of long term prognosis, the Epipage study<sup>12</sup> showed that if an isolated unilateral I-II IVH occurred at a gestation of 30-32 weeks the neonates are only slightly more likely to get CP than if no IVH occurred (i.e. 5.5 vs 4.4% (with no IVH)).

### 2. Clinical Indications for HUS

Indication	Suggested Timing of HUS
Suspected Intracranial Bleeding e.g.	Within 24 hours
bleeding disorder, severe	
thrombocytopenia, Haemoglobin drop,	
Signs of hypovolemic shock.	
Significant ischemic or hypoxic event	24-72 hours, with repeat scan in 4
Severe shock (eg. sepsis or NEC)	weeks*
Prolonged period of hypotension (often	
requiring inotropes)	
Antenatally diagnosed intracranial	24-72 hours
abnormalities	
Moderate to severe Hypoxic Ischaemic	
Encephalopathy	
Seizures or abnormal neurological signs	
Meningitis	
Suspected congenital infection	Within 1 week
Severe intrauterine growth restriction	
Multiple congenital anomalies	

<sup>\*</sup> Following a clinical insult that has caused an ischaemic brain injury an area of echodensity may appear on HUS between 24 and 48h later, but cysts (such as will be seen with PVL) do not evolve for a further 2–4 weeks<sup>13</sup>. Thus repeat HUS can be a useful tool (in combination with other clinical information) regarding the potential neurodevelopmental impact of the clinical event/s.

NOTE\* - HUS can be considered at the discretion of the treating team for neonates with other conditions not listed above.

## 3. Hydrocephalus monitoring recommendations

Neonates with ventriculomegaly or hydrocephalus require ongoing HUSS monitoring, in concert with monitoring of their head circumference. The frequency of this will be decided on an individual basis by the treating teams, but usually every week until stable.

### **Head Ultrasound Scan Procedure**

HUSS will be performed by Hunter New England Health sonographers. If there is a clinical suspicion of an intracranial abnormality after hours that will impact on clinical management neonatology staff qualified in clinician performed ultrasound scans may perform a HUS (e.g. large IVH suspected in a deteriorating premature neonate). A report will be documented in the patient's notes regarding the scan results. The images will be stored as per radiology scans for future reference, and a radiology report will be requested by the clinician performing the ultrasound.

### Communication

It is important to inform the NICU families when a HUS is required to be performed on their baby. This should also be documented on the patient's care board. The informal report will be documented in the HUS folder, if normal scan any staff can inform the parents of the baby, if report findings indicate an abnormality this should be reported back to the families by a senior clinician, Neonatal Nurse Practitioner, Neonatal Fellow or Neonatologist.

# **Patient Preparation**

It is mandatory to ensure that the patient has received appropriate information to provide informed consent and, that patient identification, correct procedure and correct site process is completed prior to any procedure.

## **Staff Preparation**

It is mandatory for staff to follow relevant: "Five moments of hand hygiene", infection control, moving safely/safe manual handling, documentation practices and to use HAIDET for patient/carer communication: **H**and hygiene **A**cknowledge, **I**ntroduce, **D**uration, **E**xplanation, **T**hank you or closing comment.

# **Equipment Requirements**

- Alcohol based hand rub
- Personal Protective Equipment
- Ultrasound Equipment and Qualified Sonographer

# **Procedure Steps**

Procedure carried out as per Radiology department practice for Cranial Ultrasound Scans

### **APPENDICES**

### 1. ANZNN Intraventricular Haemorrhage Grading Data Collection

Grade 1 - Subependymal germinal matrix haemorrhage

Grade 2 - Intraventricular haemorrhage

Grade 3 - Intraventricular haemorrhage with ventricle distended with blood

Grade 4 - Localised intraparenchymal haemorrhage

Grade 4 - Extensive intraparenchymal haemorrhage

Localised intraparenchymal haemorrhage / haemorrhagic infarction is defined as being solitary and mainly confined to one of the following territories:

Anterior Frontal:

Posterior Frontal:

Parietal:

Occipital:

Temporal:

Thalamus:

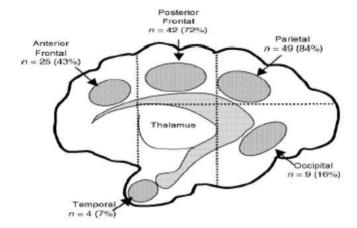

Extensive intraparenchymal haemorrhage / haemorrhagic infarction is defined as involving two or more of the territories. Note: exclude echodensity which resolves within 10 days.

## 2. ANZNN Intraventricular Haemorrhage Data 2014

FIGURE 7: Intraventricular haemorrhage in level III registrants born at less than 32 weeks gestation and survived to day 3, by gestational age, 2014

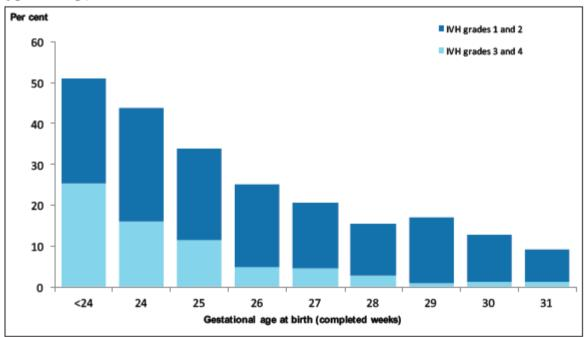

Chow, S.S.W. 2014. Report of the Australian and New Zealand Neonatal Network 2012. Sydney: ANZNN.

### References

- Leijser LM, Steggerda S, de Bruïne FT, van der Grond J, Walther FJ, van Wezel-Meijler G. Brain imaging findings in very preterm infants throughout the neonatal period: Part II. Relation with perinatal clinical data Early Human Development 85 (2009) 111–115
- Szpecht D, Szymankiewicz M, Nowak I, Gadzinowski J. Intraventricular hemorrhage in neonates born before 32 weeks of gestation—retrospective analysis of risk factors Childs Nerv Syst (2016) 32:1399–1404
- 3. Bolisetty S, Dhawan A, Abdel-Latif M, Bajuk B, Stack J, Lui K. (On behalf of NSw and ACT NICUs Data Collection) Intraventricular Hemorrhage and Neurodevelopmental Outcomes in Extreme Preterm Infants PEDIATRICS Volume 133, Number 1, January 2014; 133: 55-62.
- 4. Chow, S.S.W. 2014. Report of the Australian and New Zealand Neonatal Network 2012. Sydney: ANZNN.
- 5. Harding D, Kuschel C, Evans N. Should preterm infants born after 29 weeks' gestation be screened for IVH? J Paediatr Child Health. (1998); 34(1):57-9.
- 6. Harris NJ, Palacio D, Ginzel A, Richardson CJ, Swischuk L. Are routine Cranial Ultrasounds Necessary in Premature Infants Greater than 30 weeks Gestation? Amer J Perinatol (2007); 24 (1): 17-21
- 7. Volpe JJ (1997) Brain injury in the premature infant from pathogenesis to protection *Brain Dev* 19:519-534
- 8. Sauve R et al. Routine screening cranial ultrasound examinations for the prediction of long term neurodevelopmental outcomes in preterm infants. Paediatric Child Health Vol 6 No 1 January 2001
- 9. Kuban KC *et al.* Cranial Ultrasound Lesions in the NICU Predict Cerebral Palsy at Age 2 Years in Children Born at Extremely Low Gestational Age. J Child Neurol. (2009)24 (1): 63.
- 10. Radic JA, Vincer M, McNeely PD Temporal trends of intraventricular hemorrhage of prematurity in Nova Scotia from 1993 to 2012. J Neurosurg Pediatr. 2015 Jun;15(6):573-9
- 11. Trends in hospitalization of preterm infants with intraventricular hemorrhage and hydrocephalus in the United States, 2000-2010.AU Christian EA, Jin DL, Attenello F, Wen T, Cen S, Mack WJ, Krieger MD, McComb JG SO J Neurosurg Pediatr. 2016;17(3):260.
- 12. Ancel P *et al.* Cerebral Palsy Among Very Preterm Children in Relation to Gestational Age and Neonatal Ultrasound Abnormalities: The EPIPAGE Cohort Study. Pediatrics; Volume 117, Number 3, March 2006.
- 13. Mary Rutherford. MRI of the Neonatal Brain. 2001.

### **FEEDBACK**

Any feedback on this document should be sent to the Contact Officer listed on the front page.

Author Dr Joanne McIntosh Neonatologist/ Fellow NICU JHCH

Reviewers Paul Craven Director JHCH NICU

Javeed Travadi Deputy Director JHCH NICU Koert De Waal Neonatologist JHCH NICU

Cathy Vickery NNP JHCH NICU

Jo-Ann Davis Acting CNC Newborn Services

Vivienne Whitehead CNE JHCH NICU Anil Lakkundi Neonatologist JHCH NICU

Mark Amey NNP JHCH NICU

**Approved** Operational, Planning & Management Committee NICU,

07/09/17

Clinical Quality & Patient Care Committee 26/09/17

#### **COMMUNICATION and IMPLEMENTATION PLAN**

- 1. Awareness of this Guideline and Procedure will be promoted via email and the message board on the Neonatal HUB.
- 2. This new Clinical Guidelines, Procedures will be posted on the HNE Policy, Procedure and Guideline Directory and Hnehealthkids website.

#### MONITORING AND EVALUATION

- 1. Documentation in the head ultrasound folder to record due date for head ultrasound.
- 2. Incident investigations associated with this Guideline and Procedure will include a review of process.
- 3. The Guideline and Procedure will be amended in line with the recommendations.
- 4. Evaluation will include a review of the most current evidence as well as a consideration of the experience of Neonatal staff at JHCH in the implementation of the Guideline and Procedure.